





डा. बी. आर. अम्बेडकर संस्थान रोटरी कैंसर अस्पताल
Dr. B.R. Ambedkar Institute Rotary Cancer Hospital

अ.

OPR-6

DR. B.R.A. IRCHAHIMS, NEW DELHI

शरीरवाटं खलु धर्मसाधनम्

अस्पताल र

IRCH No. 355628

Reg. Date-09/02/2028

EMISES

Clinic: Paediatric Medical Oncology Clinic

Clinic No. 2025/3493

Deptt. MEDICAL ONCOLOGY

General



एकक/Unit

नाम

UHID-108662973

विभाग/Dept.

Name: MAHIMA

n. No.

नाम/ Name

D/O- AMARJEET YADAV

Sex/Age F/2Y

तिथि / Date of Birth

Room: Board Room (Shift: Afternoon)

Address: CHANDARPUR BARWA CHHAWANI, KUSHINAGAR, UTTAR
PRADESH, Pin: 274306, INDIA

निदान/ Diagnosis

Rto - ST-21

दिनांक/ Date

उपचार/ Treatment

16/4/26

Key to RT-OPD

Amreen Bhat

17/4/26

To register & go OPR
↓ Dr. Amit Sharma
on 18/05/2026 R#13
FRIDAY, IRCH f sepo

दान का बहुमूल्य उपहार / ORGAN DONATION-A GIFT OF LIFE

org Helpline-1060 (24 hrs.service)
available for outstation patients

Involved - Father
Reliable

- 1.
- 2.
- 3.
- 4.
- 5.

- 1/3 whitish opacity in (R) x 6 months.
(leukoconia)

HISTORY OF PRESENT ILLNESS

The parents give h/o whitish opacity in (R) since 6 months which was noticed accidentally, and took child to Gorakhpur Pvt Hospital where ultrasound was done and told tumor in (R) Eye & referred to Banaras where CT scan was done (PB) in (R) Not following subject

CT scan was done ^(FB) Not following subject
↓
confirmed ^(R) Extraocular RBE VH.
advised Neoadjuvant chemo
↓ Enucleation ↓ GA
patient was Ref to RPC.

No SI

Presented to RPO in 7/10/25

T1 mild hyperintense T2 Hypointense
12x18x12mm ± minimal
extension post contrast enhancement
of 11mm noted scleral
opti. chiasm (N) + Breed
noted

- Full Term, BW - 2 1/2 kg, NVD
- No NICU Admission
- No Developmental Delay
- No family h/o similar complaints.



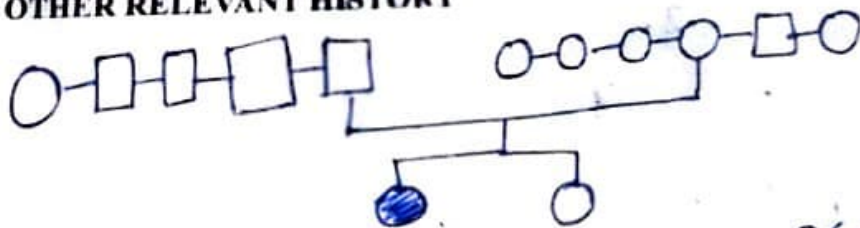

Referto to medical Oncology for EBRT

EBRI
7/11/25 → vec 1st cycle.

8/11/25 → 2nd cycle.

28/11/25 → 3rd cycle

CE MRI repeated. NRC done

CE MRI ↓
Subtle thickening of (P) ON still present
along c enhancement
Definite reduction in size (P)
- 21/12/25 4th cycle

Definite • menstruation

[31/12/25 4th cycle
21/1/26 5th cycle
2/3/26 6th cycle.

got admitted
for
Emulation

डा० राजेन्द्र प्रसाद नेत्र विज्ञान केन्द्र
Dr. Rajendra Prasad Centre for Ophthalmic Sciences
A.I.I.M.S.
Ansari Nagar, New Delhi-110029

Section

Sr. Resident Dr. Tushar

Jr. Resident Dr. Satish

Sp. Clinic No.

Ward / Bed No.

140

Age

Sex

Nationality

Family Income

Single / Married

Permanent Address

Local Address

Tele No.

Number of Family Members
(including self)

Occupation

Time

O.A.

Time

O.D.

Previous Admission / CR No.

Admission-Routine / Emergency / EHS /

Code No.

DIAGNOSIS

Primary

2nd

3rd

Right Eye

Not following

Light

Group E

Stage III A

T42NoMoHx

1)

2)

3)

No SI

Left Eye

Follows object

Conj 6/12 m at 9am

Follows Eye

1)

2)

3)

Medical / Operation
Treatment

Result - Cured / Relieved / Stationary / Failure

Photographs No.

Histopath
Report No.

wt - 10.5

next
Date of
Cycle

21/3/26

Old OP drin 19 @ 2PM

Dr Nymisha

Δ - EORB (R)

• Pt completed 6 chemo
cycle

POA
27/3/26
ward 1B
7:30AM

Date of enucleation - 27/3/26

No active intervention at present.

CFTGCF

नेत्र ईश्वरीय सवश्रेष्ठ उपहार है जिनका मनुष्य जीवन में दान करना परमश्रेष्ठ है।
इनकी पूर्ण रक्षा कीजिए ताकि ये आपकी रक्षा कर सकें।

Eyes are God's most precious gift to man kind and eye donation is the most noble deed.
Take full care of them so that they can take care of you.

Torch light Examination

UHID No. _____

LOCAL EXAMINATION

RIGHT

LEFT

EYE BALLS

Size, Shape

Position

Direction

Movements

Cover test

Convergence

EYE LIDS

Position

Palpebral aperture

Movements, Skin

Margins, Cilia

Glands, Canthi

DRAINAGE SYSTEM

Puncta, Lac. Sac :

Lac. Gland

Nasal check up

CONJUNCTIVA

Discharge, congestion.

Follicles

Scars

Bulbar

Palpabral

Fornices

Plica semilunaris

Caruncle

F.B.

① size, shape
Axial



No { Ptosis
Trichiasis
Ectropion
Entropion

Puncta apposed to
Globe
No regurgitation

No { Discharge
Congestion
Follicles
Scars
FB

② size, shape
Axial



No { Ptosis
Trichiasis
Ectropion
Entropion

Puncta apposed to
Globe
No regurgitation

No { Discharge
Congestion
Follicles
Scars
FB

CORNEA

Size, Shape
Surface, Transparency
Ulcer
Vascularization
Opacity
Degeneration
Dystrophy
Sensation
Thickness

SCLERA

Shape, Vessels
Nodules, Ectasia

ANTERIOR CHAMBER

Depth
Regularity
Contents
Angle of A.C.

IRIS

Colour Pattern
Coloboma
Vascularization

② size, shape
clear
No ulcer
No vascularisation
sensation intact

F E D C B A



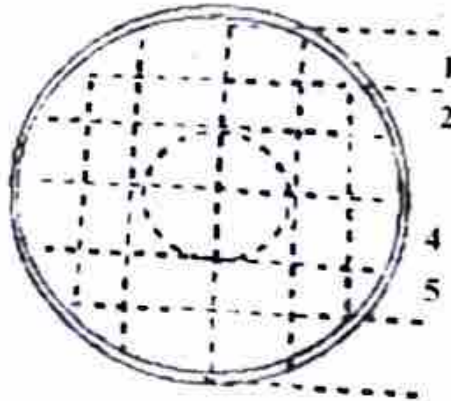

No nodules / Ectasia

2/1/3
No cells

Brown
No coloboma

② size, shape
clear
No ulcer
No vascularisation
sensation intact

A B C D E F



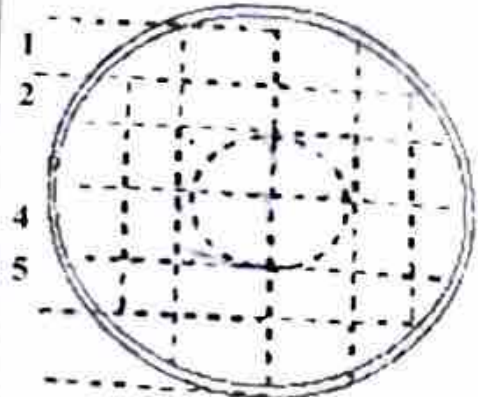

No nodules / Ectasia

VH₂
No cells

Brown
No coloboma



Histopathology Report

Ocular Pathology

Dr. Rajendra Prasad Centre for Ophthalmic Sciences

All India Institute of Medical Sciences

Ansari Nagar, New Delhi - 110029, India

Name of the Patient: Mahima

Lab Reference No. : 26-546

Age : 2.5 Years Sex : Female

Received on : 2/4/2026

UHID No. : 108662073

Date of Report : 7/4/2026

Ward : IB

Bed No. : 140

Unit Incharge : Prof. Bajaj

Nature of the Material : Enucleation

Submitted :

Report :

- Enucleated right eye ball
- Poorly differentiated ~~anaplastic~~ ~~retinoblastoma~~ ~~retinoma~~, right side (post chemotherapy) (1/10/2024)
- The tumor shows extensive calcification, subretinal fluid with retinal pigment ~~macrophages~~ macrophages and cholesterol clefts.
- The ~~iris~~ ~~retinoblastoma~~ ~~retinoma~~ and choroid are free of tumor.
- The ~~retinoma~~ shows extensive post laminar optic nerve infiltration.
- ~~The affected margin of the optic nerve is free of tumor.~~
- ypT3b NoMo.

Post chem

Reported By

S. S. S.